PERTANIKA

TROPICAL AGRICULTURAL SCIENCE

Journal homepage: http://www.pertanika.upm.edu.my/

A Case Study of Protozoan Parasite Gregarine *Nematopsis* spp. (Apicomplexa: Sporozoa) Infestation in Mangrove Oyster *Crassostrea belcheri* Imported from Thailand

Kua, B. C.^{1*}, Mohd. Salleh, M. T.² and Noraziah, M. R.¹

¹National Fish Health Research Centre, NaFisH FRI Batu Maung, 11960 Batu Maung, Penang, Malaysia ²National Fish and Prawn Production and Research Centre, FRI Pulau Sayak, 08500 Kota Kuala Muda, Kedah, Malaysia

ABSTRACT

One hundred mangrove oysters (weight: 248.41 ± 28.41 g and length: 10.69 ± 0.73 cm) from Thailand meant for human consumption were examined for parasite infestation. Gross observation showed that the infestation comprised mostly cliona (43%) followed by mud (1%) and water blister (1%). Histopathological study revealed high prevalence of gregarine Nematopsis sp oocysts (99%), metaplasia (92%), inclusion cells (15%), brown cells (14%), oedema (5%), ceriod (8%) and abscess (1%). A large number of phagocytes with gregarine oocysts inside the gill and connective tissues were observed. Most of the oocysts were located within parasitophorous vacuoles and phagocytes. The oocysts appeared ellipsoidal at 73.55µm wide and 140.56µm long with a thick outer surface. The clusters of oocysts consisted of a single vermiform sporozoite engulfed by phagocytes. The number of oocysts in each phagocyte varied ranging from 1 to 9 with an average of 4.9. The findings revealed that gregarine oocysts did not cause much pathological damage as there was no irregular arrangement and disruption of gill filament or loss of cilia. Similar histopathology was also observed in four molluscs (i.e. Anadara granosa, Perna viridis and Arcuatula arcuatula and Paphia undulate) as reported in Thailand, and three cultivated molluscs (A. granosa, P. viridis and C. iredalei) as reported in Malaysia. The present study provides significant baseline information on the health profile of the important molluscan species, particularly on Nematopsis spp. infestation in oysters.

ARTICLE INFO

Article history: Received: 5 July 2010 Accepted: 26 January 2013

E-mail addresses: kuabeng@fri.gov.my (Kua, B. C.) salehtaha93@yahoo.com (Mohd. Salleh, M. T.), norazianr@gmail.com (Noraziah, M. R.) * Corresponding author

ISSN: 1511-3701 © Universiti Putra Malaysia Press

Keywords: Mangrove oyster, *Crassostrea belcheri*, protozoa, *Nematopsis* sp., oocysts

INTRODUCTION

Crassostrea belcheri, known locally as mangrove oyster or white-scar oyster in Thailand, is mainly cultured in Asia, particularly in Thailand and Malaysia. Four species of ovsters are found in Malaysia, namely, Crassostrea belcheri, C. rivularis, Saccostrea cucullata and Ostrea folium. Among the four species, C. belcheri is mainly cultured with an average production of 1000 tones per year. The production of oysters in Malaysia is low compared to the production of other bivalve species (Table 1) (Annual Fisheries Statistics 2006, 2007, 2008, 2009 & 2010). Crassostrea belcheri is in high demand from the local Malaysian seafood market, and generally, the demand is higher than the local supply. The importation of oysters from Thailand is an alternative measure by local suppliers to fulfill the high demands. Generally, the oysters are sold in shell-on forms which are consumed fresh.

In Malaysia, a monitoring programme on the molluscan health focusing on the Office International des Epizooties (OIE) revealed that gregarine was the most frequently listed parasite since 1999 until 2009, which showed that gymnospores of gregarine (*Nematopsis* sp.) were the parasites most frequently encountered in tropical oysters (*Crassostrea iredalei*) and blood cockles (*Anadara granosa*). Although they can be observed in most of the specimens in both cultured species, no significant health effects have been found. Bower and McGladdery (2001) reported that gymnospores and oocysts of gregarines are usually associated with a focal, benign inflammatory response and there is no serious effect on or damage to the host. Gymnospores need marine arthropods such as crabs or shrimps in order to complete their life cycle. Hence, multiplication of gregarines is limited to bivalves.

Mass mortality caused by gregarine *Nematopsis* sp. has not been reported in Malaysia although mass mortality of cockles and clams in Portugal had been associated with it (Azevedo & Cachola, 1992). Infection of Apicomplexan protozoan *Nematopsis* has been regularly reported in molluscs, which acts as the intermediate host with crustaceans as the definitive host (Spraque, 1970; Lee *et al.*, 2000; Tuntiwaranuruk *et al.*, 2004 and 2008). In Thailand, infestation of gregarine *Nematopsis* spp. has been widely reported in bivalve species, such as cockles (*A. granosa*), mytilid mussels (*P. viridis* and *A. arcuatula*) and venerid

Species	2006	2007	2008	2009	2010
Blood cockle	45.674	49.620	61,138	64,938	78,024
Green mussels	6.904	4.034	8,993	10,596	10,529
Oysters	915	869	275	2,128	812

Total production of cultured molluscan (tonnes) in Malaysia from 2006 to 2010.

TABLE 1

clams (*P. undulate*) except rock oysters (*Saccostrea cucullata*) during a survey of infestation of *Nematopsis spp* sporozoites in Thailand (Tuntiwaranuruk *et al.*, 2004). *Nematopsis* sp., *Tylocephalum* sp., *digenetic trematodes* and *ciliates* were also reported from *C. iredalei* in the Philippines (Erazo-Pagador, 2010). In Malaysia, our survey of OIE listed parasites in tropical oysters (*C. iredalei*) in 2000 and 2003 found a prevalence of gregarine *Nematopsis* sp. oocyst, ranging from 33.33% to 73.33% (Kua & Taha, 2004).

Despite the commercial value and gradual increase in the production of C. belcheri in Malaysia, there has been no report or any specific study on problematic diseases of the oysters. Several reports on the diseases, particularly those caused by parasites, have been described from various shellfish in other countries (Sindermann, 1990). Itoh (2002) reported the paramysean ovarian parasite in pacific oysters and the economic loss caused by the disease, which was estimated to be a few hundred million Japanese yen in Okayama Prefecture. Imanaka et al. (2001) reported that the ovarian parasite may kill wild oysters. Taveekijakarn et al. (2008) also highlighted on the occurrence of Marteilia sp., Perkinsus sp., and trematodes in oyster samples from the Gulf of Thailand. In Malaysia, a molluscan health monitoring programme has been initiated focusing on the OIE listed parasites in three main species (C. iredalei, P. viridis and A. granosa). In 2007, we had an opportunity to investigate 100 specimens of mangrove oysters (C. belcheri)

imported from Thailand as provided by the Fish Quarantine Centre, Bukit Kayu Hitam, Kedah. Thus, the main objective of this study was to examine the presence of parasites in these imported mangrove oysters. The findings were significant and contributed new knowledge to the research community, especially on *Nematopsis* infestation in the commercially important mangrove oysters, *C. belcheri*.

MATERIALS AND METHODS

All the 100 specimens of C. belcheri were measured, opened and examined for colour, conditions (fat, medium or watery), macroparasites, as well as shell and tissue abnormalities. The body was removed and fixed in 10% buffered formalin for 4 hours. The fixed specimens were then cut in crosssection at the gills, stomach, digestive gland and intestine with 2-3 cm of thickness. The specimens were fixed again with the same fixative for another 24 hours before being processed by an automatic tissue processor (Leica ASP 300, Germany) and embedded in paraffin wax. The embedded specimens were sectioned at 5 µm thick, stained with haematoxylin and eosin (H&E), and finally mounted with DPX before being examined under a compound microscope (Leica DM5000B, Leica Microsystems, Germany) connected to a digital camera (Leica DFC 320, Leica Microsystems, Germany) and equipped with a computer software (Leica QWin, Leica Microsystems, Germany). The histological techniques were based on the method suggested by Humason (1979).

RESULTS AND DISCUSSION

Gross observation on the mangrove oysters showed mostly cliona (43%) followed by mud (1%) and water blister (1%). Fouling organisms, such as barnacles, ascidians and algae, were not observed during the study. The post-harvest cleaning process should have largely reduced the fouling organisms on the oysters before being exported to Malaysia, therefore, only a few fouling organisms were observed in the present study. Apart from the fouling organisms, small crabs and polychaete worms were also found on the soft tissues of the oysters. The cleaning process after the mangrove oysters were harvested from the culture sites before exporting to Malaysia resulted in the observation of a few fouling organisms.

Histopathological sections revealed high infestation of gregarine Nematopsis sp. oocysts (99%), metaplasia (92%), inclusion cells (15%), brown cells (14%), oedema (5%), ceriod (8%) and abscess (1%). Large numbers of phagocytes with gregarine oocyts were seen in the gills and connective tissues (Fig.1). Most of the gregarine oocysts were located within parasitophorous vacuoles and phagocytes (Fig.2). The clusters of gregarine oocysts showed individual gregarine oocysts, which consisted of a single vermiform sporozoite engulfed by phagocytes. The number of gregarine oocysts in each phagocyte varied from 1 to 9 with an average number of 4.9. The gregarine oocysts appeared ellipsoidal $(73.55 \pm 24.69 \,\mu\text{m} \text{ wide and } 140.56 \pm 27.77$ um long) with a thick outer surface. The comparison of the diameter of gregarine

oocysts showed that there was a slight difference in size. The diameter of the single ellipsoidal oocyts in the study was bigger compared to *Nematopsis mytella* (12.9 - 13µm long with 8.0 - 8.6 µm wide) as reported for *C. rizophorae* from Brazil (Padovan *et al.*, 2003) and *Nematopsis spp*. (10 - 15 µm long with 6.4 - 12.7 µm wide) from Thailand (Tuntiwaranuruk *et al.*, 2004).

Infestation of gregarine Nematopsis sp oocysts in other bivalve species has been documented (Table 2). However, gregarine Nematopsis sp. oocyst infestation of cultured or wild oyster C. belcheri from Thailand and Malaysia has never been reported. This study reports a prevalence of 99% of gregarine oocysts in C. belcheri from Thailand, which provides baseline information on health profile of the important molluscan species, particularly on Nematopsis sp. infestation in oysters. If high prevalence occurs under the condition of food shortage or reduced water flow, the abundant presence of parasites in the gills of oysters could further reduce gas exchanges and food intake, thus weakening the infected oyster.

However, there are several reports on high prevalence of gregarine oocyst infestation in molluse, which do not show significant health effects. Carballal *et al.* (2001) mentioned the prevalence (76%) of *N. veneris*, *N. ostrearum*, and *N. schneideri*, *Nematopsis spp.* with low intensity occurring in clam, *Cerastoderma edule*, from 34 locations along the coasts of Galicia, Spain, which showed no impact on the health of the clam. Desser and Bower (1997) highlighted little evidence of pathological A Case Study of Protozoan Parasite Gregarine Nematopsis spp. (Apicomplexa: Sporozoa) Infestation in Mangrove Oyster

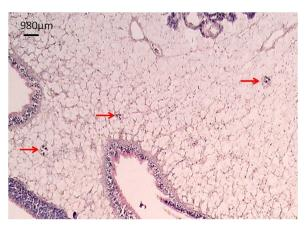

Fig.1: Phagocytes with gregarine oocyts (arrow) in connective tissues of mangrove oyster infested with *Nematopsis* sp. Hematoxylin and Eosin. Magnification: x40. Scale bar: $12 \text{ mm} = 980 \text{ }\mu\text{m}$.

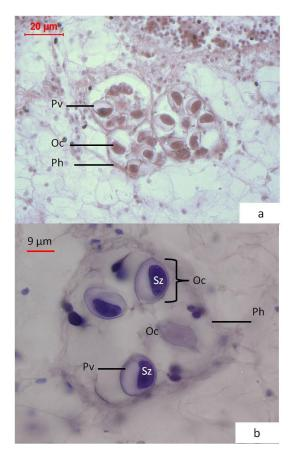

Fig.2: Histological section of connective tissue in mangrove oyster infected with *Nematopsis* sp. (a). Three phagocytes (Ph) of *C. belcheri* showing oocyts (Oc) within parasitophorous vacuoles (Pv) and (b). One phagocyte (Ph) with three oocysts (Oc), each one in a parasitophorous vacuole (Pv) with sporozoite(Sz). Hematoxylin and Eosin. Magnification: (a).x200, (b).x1000, Scale bar: (a). $3cm = 20 \mu m$ and (b). $1cm = 9 \mu m$.

effect on *Protothaca staminea*_even though cyst infestations were 70 and 100%. Uddin *et al.* (2011) showed that the blood cockles from the Straits of Malacca were infected with *Nematopsis sp.* without any sign of pathological damage. Despite wide reports of no pathogical impact of *Nematopsis sp.* infestation on bivalves, there were a few reports on the pathological significance of *Nematopsis sp.* (Azevedo & Cachola, 1992, Tuntiwaranuruk *et al.*, 2004 and 2008).

In this study, pathological damage was caused by gregarine *Nematopsis* sp. Oocysts, which was comparatively minimal as compared to some irregular arrangement and disruption of gill filaments and loss of cilia in severe infection as reported by Tuntiwaranuruk *et al.* (2008). According to them, high infestation of *Nematopsis_sp.* oocysts could cause a large number of phagocyte presence in the gill lumen of *Perna viridis* leading to the obstruction of water flow and indirectly reducing the filtering efficiency and food intake (Tuntiwaranuruk *et al.*, 2004). The histopathology of this study was similar to previous cases on *A. granosa, P. viridis* and *A. arcuatula* and *P. undulate* reported in Thailand (Tuntiwaranuruk *et al.*, 2004) and three cultivated bivalves (*A. granosa, P. viridis* and *C. iredalei*) in Malaysia .

TABLE 2

Nematopsis spp.	reported	from wild	l or cultur	ed bivalves.

Host species	Bivalves group	Reported Nematopsis species	Location	References
Crassostrea rizophorae	Oyster	Nematopsis mytella	Brazil	Padovan et al., 2003
Callista chione	Clam	Nematopsis sp.	Italy	Canestri-Trotti <i>et al.</i> , 2000
Anadara granosa	Blood cockle	Nematopsis sp.	Thailand	Tuntiwaranuruk <i>et al.</i> , 2004
Anadara granosa	Blood cockle	Nematopsis sp.	Malaysia	Uddin et al., 2010
Perna viridis	Green Mussel	Nematopsis sp.	Thailand	Tuntiwaranuruk <i>et</i> al., 2004
Perna viridis	Green Mussel	Nematopsis sp.	Malaysia	Kua and Taha, 2004
Cerastoderme edule	Clam	Nematopsis sp.	Portugal	Azevedo and Cachola, 1992
Ruditapes decussatus	Clam	Nematopsis sp.	Portugal	Azevedo and Cachola, 1992
Arcuatula arcuatula	Clam	Nematopsis sp.	Thailand	Tuntiwaranuruk <i>et</i> al., 2004
Paphia undulate	mussel	Nematopsis sp.	Thailand	Tuntiwaranuruk <i>et</i> al., 2004
Crassostrea iredalei	Tropical oyster	Nematopsis sp.	Philippines	Erazo-Pagador, 2010
Crassostrea iredalei	Tropical osyter	Nematopsis sp.	Malaysia	Kua and Taha, 2004

A Case Study of Protozoan Parasite Gregarine Nematopsis spp. (Apicomplexa: Sporozoa) Infestation in Mangrove Oyster

CONCLUSION

In this study, high prevalence (99%) of mild to moderate gregarine *Nematopsis* infestation with phagocytic response was observed in the *C. belcheri* specimens imported from Thailand. This study provides important baseline information on health profile of the mangrove oyster *C. belcheri* to the research community, especially on *Nematopsis* infestation in oysters.

ACKNOWLEDGEMENTS

The authors are grateful to the Fish Quarantine Centre, Kedah, for supplying the specimens for this study.

REFERENCES

- Azevedo, C., & Cachola, R. (1992). Fine structure of the apicomplexa oocyst of Nematopsis sp, of two marine bivalve mollusc. *Diseases of Aquatic Organism, 14*, 69-73.
- Bower, S. M., & MacGladdery, S. E. (2001). Synopisis of infectious Diseases and parasites of commercially exploited shellfish: Gregarine Parsitism of oysters and clam. Retrieved from http://www-sci.pac.dfo-mpo.gc.ca/shelldis/ pages/gegpoy_e.htm.
- Carballal, M. J., Iglesias, D., Santamarina, J., Ferro-Soto, B., & Villalba, A. (2001). Parasites and pathologic conditions of the cockle Cerastoderma edule populations of the coast of Galicia (NW Spain). *Journal of Invertebrate Pathology*, 78, 87-97.
- Department of Fisheries Malaysia (2006). Annual Fisheries Statistics, 2006. Department of Fisheries Malaysia (p.1-2). Retrieved from http://www.dof.gov.my/c/document_library/ get_file?uuid=e7d61379-45cf-40d7-b0b1fb1e08027518&groupId=10131

- Department of Fisheries Malaysia (2007). *Annual Fisheries Statistics*, 2007. Department of Fisheries Malaysia.
- Department of Fisheries Malaysia (2008). Annual Fisheries Statistics, 2008. Department of Fisheries Malaysia. Retrieved from http://www. dof.gov.my/html/themes/moa_dof/documents/ Jadual akuakultur V ii.pdf.
- Department of Fisheries Malaysia (2009). Annual Fisheries Statistics, 2009 (pp. 2-3). Department of Fisheries Malaysia. Retrieved from http:// www.dof.gov.my/html/themes/moa_dof/ documents/Jadual_akuakultur_V_ii.pdf
- Department of Fisheries Malaysia (2010). Annual Fisheries Statistics, 2010 (pp. 2-3). Department of Fisheries Malaysia. Retrieved from http:// www.dof.gov.my/html/themes/moa_dof/ documents/jadual_pendaratan_marin_%20 aquaculture.pdf
- Desser, S. S., & Bower, S. M. (1997). The distribution, prevalence, and morphological features of the cystic stage of an apicomplexan parasite of native littleneck clams (*Protothaca staminea*) in British Columbia. *The Journal of Parasitology*, 83, 642-646.
- Erazo-Pagador, G. (2010). A parasitological survey of slipper-cupped oyster (Crassostrea iredalei Faustino, 1932) in the Philippines. *Journal of Shellfish Research, 29*, 177-179.
- FAO (1988). Status of oyster culture in selected Asian countries. Fisheries and Aquaculture Department. p. 97
- Humsaon, G. L. (1979). *Animal tissue techniques*. San Francisco: W. H. Freeman and Company.
- Imanaka, S., Itoh, N., Ogawa, K., & Wakanayashi, H. (2001). Seasonal fluctuations in the occurrence of abnormal enlargement of the ovary of pacific oyster *Crassostrea gigas* at Gokasho Bay, Mie, Japan. *Fish pathology*, *36*, 83-91.

- Itoh, N., Tadashi, O., Ogawa, K., & Wakanayashi, H. (2002). Identification and development of a paramyxean ovarian parasite in the pacific oyster *Crassostrea gigas. Fish pathology*, 37, 23-28.
- Kua, B. C., & Taha, M.S. (2004). A Preliminary Observation of Parasitic Infestation on Blood Cockles (*Anadara granosa*) and Tropical Oyster (*Crassostrea iredalei*) in Northern Peninsular Malaysia. *Malaysian Fisheries Journal*, 3, 125-129.
- Lee, J. J., Leedale, G. F., & Bradbury, P. (2000). An illustrated guide to the protozoa (2nd Ed.), Society of Protozoologists (pp. 190-369). USA: Allen Press.
- Sindermann, C. J. (1990). Principal diseases of marine fish and shellfish (Vol. 2). *Diseases of marine shellfish* (2nd Edn). San Diego: Academic Press.
- Somwang, S., Pairat, S., Janthira, K., & Toshiaki, O. (2010). Quality changes in oyster (*Crassostrea belcheri*) during frozen storage as affected by freezing and antioxidant. *Food Chemistry*, 123, 286–290.
- Taveekijakarn, P., Somsiri, T., Puttinaowarat,S., Tundavanitj, S., Chinabut, S., & Nash, G. (2008). Parasitic fauna of rock oyster (*Saccostrea forskali*) cultured in Thailand. In M. G. Bondad-Reantaso, C. V. Mohan, M. Crumlish & R. P. Subasinghe (Eds.), *Diseases in Asian aquaculture* VI (p. 335-342). Manila, Philippines: Fish Health Section. Asian Fisheries Society.

- Tuntiwaranuruk, C., Chalermwat, K., Upatham, E.S., Kruatrachue, M., & Azevedo, C. (2004). Investigation of Nematopsis spp. Oocysts in 7 species of bivalves from Chonburi province, Gulf of Thailand. *Diseases of Aquatic Organisms*, 58, 47-53.
- Tuntiwaranuruk, C., Chalermwat, K., Pongsakchat, V., Meepool, A., Upatham, E. S., & Kruatrachue, M. (2008). Infection of *Nematopsis* oocysts in different size classes of farmed mussel *Perna viridis* in Thailand. *Aquaculture*, 281, 12-16.
- Uddin, M. Jasim., Zulfigar,Y., Munawar, K., & Shau-Hwai, A.T. (2010). Parasites of blood cockle (*Anadara granosa* Linnaeus, 1758) from the Straits of Malacca. *Journal of Shellfish Research.*, 30(3), 875-880.